

16/5/18

To whom it may concern,

This is to confirm that the magnetic resonance images (MRI) of Statuesque Betty Boop obtained on the 10<sup>th</sup> May 2018 were reviewed. She presented for routine syringomyelia screening.

Her details are as follows:

Griffon Bruxellois (rough), female, DOB 16/01/2015, Reg No. 900079000010905

Owner: Ms C Jones

These images revealed:

- Chiari malformation (CM) of the caudal skull: Yes, cerebellar indentation (CM1)
- Dilation of the central canal/syringomyelia (SM): No (SM0)





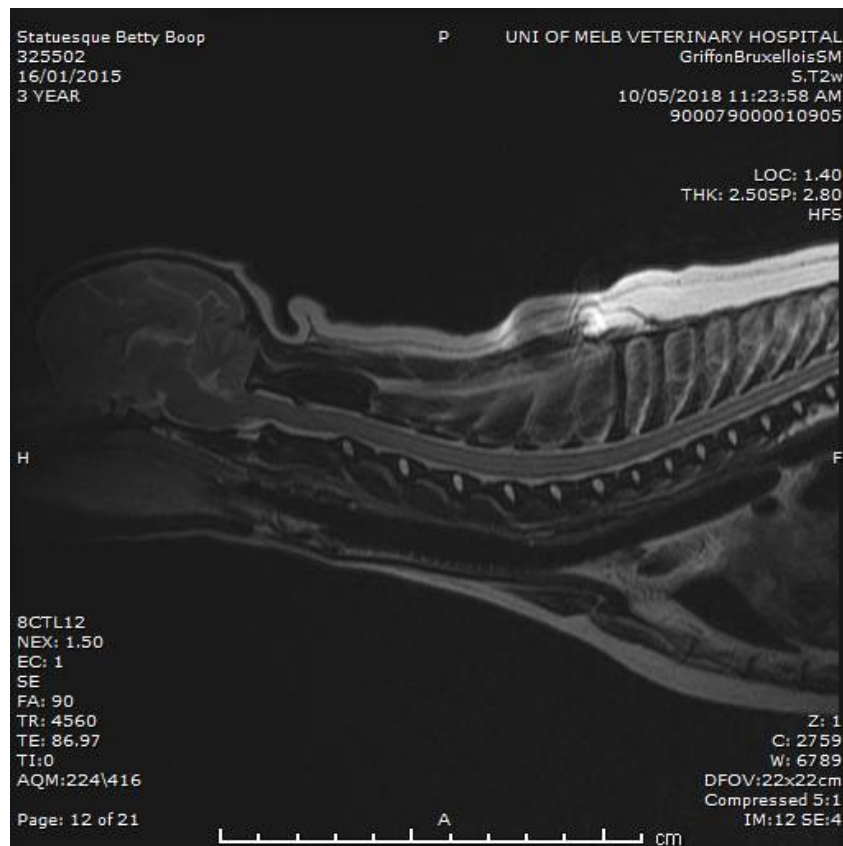

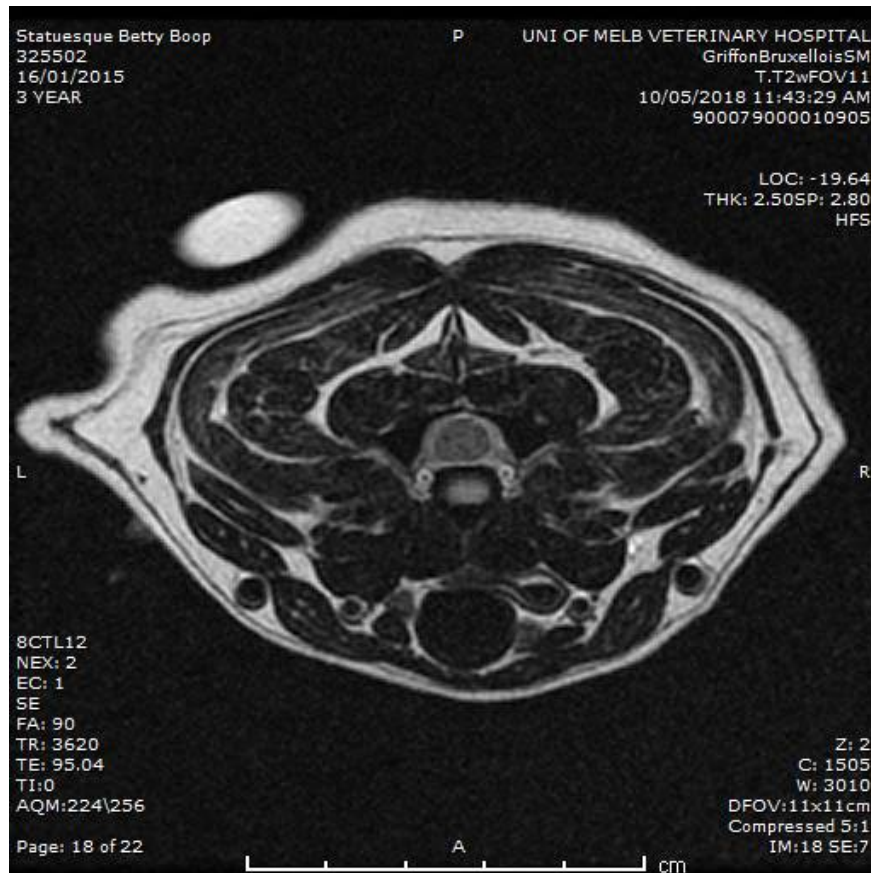

Using the British Veterinary Association (BVA)/Kennel Club (KC) SMSM scheme, the grading for SM is 0b.

Sincerely,

Matthias Le Chevoir  
DVM, Dip ECVN

